Brain Tumor Segmentation Network Using Attention-based Fusion and Spatial Relationship Constraint

Chenyu Liu¹, Wangbin Ding¹, Lei Li^{2,3,4}, Zhen Zhang¹, Chenhao Pei¹, Liqin Huang^{1,*}, and Xiahai Zhuang^{2,*}

¹ College of Physics and Information Engineering, Fuzhou University, Fuzhou, China
² School of Data Science, Fudan University, Shanghai, China

³ School of Biomedical Engineering, Shanghai Jiao Tong University, Shanghai, China

 $^4\,$ School of Biomedical Engineering and Imaging Sciences, King's College London,

London, UK

Abstract. Delineating the brain tumor from magnetic resonance (MR) images is critical for the treatment of gliomas. However, automatic delineation is challenging due to the complex appearance and ambiguous outlines of tumors. Considering that multi-modal MR images can reflect different tumor biological properties, we develop a novel multi-modal tumor segmentation network (MMTSN) to robustly segment brain tumors based on multi-modal MR images. The MMTSN is composed of three sub-branches and a main branch. Specifically, the sub-branches are used to capture different tumor features from multi-modal images, while in the main branch, we design a spatial-channel fusion block (SCFB) to effectively aggregate multi-modal features. Additionally, inspired by the fact that the spatial relationship between sub-regions of the tumor is relatively fixed, e.g., the enhancing tumor is always in the tumor core, we propose a spatial loss to constrain the relationship between different sub-regions of tumor. We evaluate our method on the test set of multi-modal brain tumor segmentation challenge 2020 (BraTs2020). The method achieves 0.8764, 0.8243 and 0.773 Dice score for the whole tumor, tumor core and enhancing tumor, respectively.

Keywords: Brain tumor \cdot Multi-modal MRI \cdot Segmentation.

1 Introduction

Gliomas are malignant tumors that arise from the canceration of glial cells in the brain and spinal cord [16]. It is a dangerous disease with high morbidity, recurrence and mortality. The treatment of gliomas is mainly based on resection.

^{*} L Huang and X Zhuang are co-senior and corresponding authors: hlq@fzu.edu.cn; zxh@fudan.edu.cn. This work was funded by Fujian Science and Technology Project (Grant No. 2019Y9070, 2020J01472), National Natural Science Foundation of China (Grant No. 61971142), Shanghai Municipal Science and Technology Major Project (Grant No. 2017SHZDZX01).

Therefore, accurate brain tumor segmentation plays an important role in disease diagnosis and therapy planning [4]. However, automatic tumor segmentation is still challenging, mainly due to the diverse location, appearance and shape of gliomas.

The multi-modal magnetic resonance (MR) images can provide complementary information for the anatomical structure. It has been largely used for clinical applications, such as brain, heart and intervertebral disc segmentation [17,20,11]. As reported in [13], T2 weighted (T2) and fluid attenuation inverted recovery (Flair) images highlight the peritumoral edema, while T1 weighted (T1) and T1 enhanced contrast (T1c) images visualize the necrotic and non-enhancing tumor core, and T1c futher presents the region of the enhancing tumor. Therefore, the application of the multi-modal MR images for brain tumor segmentation has attracted increasing attention.

Most conventional multi-modal brain tumor segmentation approaches are based on classification algorithms, such as support vector machines [10] and random forests [12]. Recently, based on deep neural network (DNN), Havaei et al. proposed a convolutional segmentation network by using 2D multi-modal images [8], but 2D convolutions can not fully leverage the 3D contextual information. Kamnitsas et al. proposed a multi-scale 3D CNN which can perform brain tumor segmentation by processing 3D volumes directly [9]. Compared to the state-ofthe-art 3D network, their model can incorporate both local and larger contextual information for segmentation. Additionally, they utilized a fully connected conditional random fields as the post-processing to refine the segmentation results. According to the hierarchical structure of the tumor regions, Wang et al. decomposed the multiple class segmentation task into three cascaded sub-segmentation tasks and each of the sub tasks is resolved by a 3D CNN [15]. Furthermore, Chen et al. proposed a end-to-end cascaded network for multi-label brain tumor segmentation [6]. However, such a cascaded method ignored the correlation among the tasks. To tackle this, Zhou et al. [18] presented a multi-task segmentation network. They jointly optimized multiple class segmentation tasks in a single model to exploit their underlying correlation.

In this work, we develop a fully automatic brain tumor segmentation method based on 3D convolution neural network, which can effectively fuse complementary tumor information from multi-modal MR images. The main contributions of our method are summarized as follows:

(1) We propose a novel multi-modal tumor segmentation network (MMTSN), and evaluate it on the multi-modal brain tumor segmentation challenge 2020 (BraTs2020) dataset [1,2,3,4,13].

(2) We propose a fusion block based on spatial and channel attention, which can effectively aggregate multi-modal features for segmentation tasks.

(3) Based on our network, we design a spatial constraint loss. The loss regularizes the spatial relationship of the sub-regions of tumor and improves the segmentation performance.

2 Method

2.1 Multi-modal Tumor Segmentation Network

Multi-modal MR images can provide different biological properties of tumor. We propose a MMTSN to fully capture this modality-specific information. Figure 1 shows the architecture of the MMTSN. It is composed of three sub segmentation branches (S_{WT}, S_{TC}, S_{ET}) and a main segmentation branch (S_{BT}) .

Given a multi-modal MR image $I_{mul} = (I_{T1}, I_{T1c}, I_{T2}, I_{Flair})$, the S_{WT} is used to capture the whole tumor region (WT) by I_{T2} and I_{Flair} images; the S_{TC} aims to acquire tumor core region (TC) by I_{T1} and I_{T1c} images; and the S_{ET} is intent to extract enhanced tumor region (ET) by I_{T1c} image. Therefore, the loss functions of the three branches are defined as

$$\mathcal{L}oss_{WT} = 1 - \mathcal{D}ice(L_{WT}, \tilde{L}_{WT}), \tag{1}$$

$$\mathcal{L}oss_{TC} = 1 - \mathcal{D}ice(L_{TC}, \hat{L}_{TC}), \qquad (2)$$

$$\mathcal{L}oss_{ET} = 1 - \mathcal{D}ice(L_{ET}, L_{ET}), \tag{3}$$

where $\mathcal{D}ice(A, B)$ calculates the Dice score of A and B, (L_{WT}, L_{TC}, L_{ET}) and $(\hat{L}_{WT}, \hat{L}_{TC}, \hat{L}_{ET})$ are corresponding gold standard and predicted label of regions (WT, TC, ET), respectively.

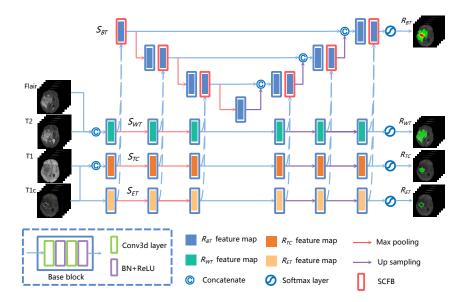

Fig. 1. Overview of the MMTSN architecture. The network contains three subbranches to capture modality-specific information, and a main the branch to effectively fuse multi-modal features for tumor segmentation.

4 Liu et al.

Having the sub-branches constructed, the multi-modal feature maps in (S_{WT}, S_{TC}, S_{ET}) can be extracted and propagated to S_{BT} for segmentation. The backbone of the S_{BT} is in U-Shape [14]. To effectively fuse complementary information, we also design a spatial-channel attention based fusion block (see 2.2 for details) for multi-modal feature aggregation. The S_{BT} jointly performs edema, enhancing and non-enhancing&necrotic regions segmentation, and the loss function is

$$\mathcal{L}oss_{BT} = 1 - \mathcal{D}ice(L_{BT}, L_{BT}), \tag{4}$$

where L_{BT} and \hat{L}_{BT} are the gold standard and predicted label of all sub-regions of the tumor, respectively. Finally, the overall loss function of the network is

 $\mathcal{L}oss_{MMTSN} = \mathcal{L}oss_{BT} + \lambda_{WT}\mathcal{L}oss_{WT} + \lambda_{TC}\mathcal{L}oss_{TC} + \lambda_{ET}\mathcal{L}oss_{ET} + \lambda_{SC}\mathcal{L}oss_{SC},$ (5)

where λ_{WT} , λ_{TC} , λ_{ET} and λ_{SC} are hyper-parameters, and the $\mathcal{L}oss_{SC}$ is the spatial constraints loss (see 2.3 for details).

2.2 Spatial-Channel Fusion Block (SCFB)

We present a spatial-channel attention based fusion block to fuse multi-modal information for segmentation. According to [5], channel attention can effectively re-calibrate channel-wise feature responses, while spatial attention highlights region of interest. Therefore, combining channel and spatial attention in our fusion block can emphasize feature maps and interest regions for the tumor.

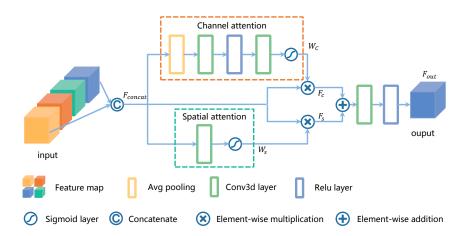

Fig. 2. The spatial-channel attention based fusion block.

The design of SCFB is shown in Figure 2. Assume that we have three feature maps (F_{WT}, F_{TC}, F_{ET}) from (S_{WT}, S_{TC}, S_{ET}) and one previous output F_{BT} from the S_{BT} . The SCFB first concatenate $(F_{WT}, F_{TC}, F_{ET}, F_{BT})$ to obtain

 F_{concat} . Then, channel attention and spatial attention are applied to both emphasize informative feature maps and highlight interest regions of F_{concat} . In the SCFB, the channel attention can be defined as

$$F_c = W_c \odot F_{concat},\tag{6}$$

$$W_c = \sigma(k^{1 \times 1 \times 1} \alpha(k^{1 \times 1 \times 1} AvgPool(F_{concat}))), \tag{7}$$

where F_c is the output feature maps of the channel attention block, W_c is the channel-wise attention weight and \odot is the element-wise multiplication, $k^{a \times b \times c}$ is defined as a convolutional layer with a kernel size of $a \times b \times c$, α and σ is a ReLU layer and sigmoid activation respectively. Meanwhile, the spatial attention can be formulated as

$$F_s = W_s \odot F_{concat},\tag{8}$$

$$W_s = \sigma(k^{1 \times 1 \times 1} F_{concat}), \tag{9}$$

where F_s is defined as output feature maps of the spatial attention block and W_c is the spatial-wise attention weight. Finally, we combine the output feature maps of channel attention block and spatial attention block by add operation. Therefore, the final output of the SCFB is

$$F_{out} = \alpha(k^{3 \times 3 \times 3}(F_c + F_s)). \tag{10}$$

2.3 Spatial Relationship Constraint

As shown in Figure 3, there are spatial relationship between different sub-regions of tumor, i.e, TC is in WT, and the TC contains ET. Thus, we adopt these relationships as spatial constraints (SC) to regularize the segmentation results of MMTSN.

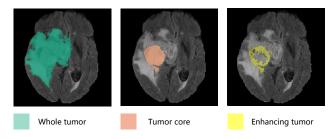

Fig. 3. Spatial relationship of different sub-regions in glioma

In section 2.1, we have constructed three sub-branches (see Figure 1) to predict the WT, TC and ET from different MR images separately. The spatial constraint can be formulated based on the prediction result of each branch,

$$\mathcal{L}oss_{SC}^{WT,TC} = 1 - \frac{\sum\limits_{x \in \Omega} \hat{L}_{WT}(x) \cdot \hat{L}_{TC}(x)}{\sum\limits_{x \in \Omega} \hat{L}_{TC}(x)},$$
(11)

6 Liu et al.

$$\mathcal{L}oss_{SC}^{TC,ET} = 1 - \frac{\sum\limits_{x \in \Omega} \hat{L}_{TC}(x) \cdot \hat{L}_{ET}(x)}{\sum\limits_{x \in \Omega} \hat{L}_{ET}(x)},$$
(12)

where the Ω is the common spatial space. Ideally, the $\mathcal{L}oss_{SC}^{WT,TC}$ (or $\mathcal{L}oss_{SC}^{TC,ET}$) is equeal to 0 when the WT (or TC) completely contains TC (or ET). Finally, the total spatial constraint loss is

$$\mathcal{L}oss_{SC} = \mathcal{L}oss_{SC}^{WT,TC} + \mathcal{L}oss_{SC}^{TC,ET}.$$
(13)

The auxiliary $\mathcal{L}oss_{SC}$ enforces consistent spatial relationship between the subbranches, so that the feature maps of each sub-branch can retain more accurate spatial information to improve the segmentation performance in the main branch.

3 Experiment

3.1 Dataset

We used the multi-modal BraTs2020 dataset to evaluate our model. The training set contains images I_{mul} from 369 patients, and the validation set contains images I_{mul} from 125 patients without the gold standard label. Each patient was scanned with four MRI sequences: T1, T1c, T2 and Flair, where each modality volume is of size $240 \times 240 \times 155$. All the images had already been skullstriped, re-sampled to an isotropic $1mm^3$ resolution, and co-registered to the same anatomical template.

3.2 Implementations

Our network was implemented in PyTorch, and trained on NVIDIA GeForce RTX 2080 Ti GPU. In order to reduce memory consumption, the network processed an image patch-wisely. For each I_{mul} , we normalized intensity values, and extracted multi-modal patches $P_{mul} = (P_{T1}, P_{T1c}, P_{T2}, P_{Flair})$ with a size of $4 \times 64 \times 64 \times 48$ from it by sliding window technique. Then the patches can be feed into the network for training and testing. Additionally, the gamma correction, random rotation and random axis mirror flip are adopted for data augmentation to prevent overfitting during model training. The hyper-parameter in λ_{WT} , λ_{ET} , λ_{TC} and λ_{SC} were set to 0.5, 0.6, 0.6 and 0.5, respectively (see Eq. 5). Finally, the network parameters can be updated by minimizing the $\mathcal{L}oss_{MMTSN}$ with Adam optimizer (learning rate=0.001).

3.3 Results

To evaluate the performance of our framework, the Dice and 95th percentile of the Hausdorff Distance (HD95) are used as criteria. Table 1 shows the final result of our method on test set. Furthermore, To explore the advantage of our network architecture, SCFB module and the SC loss, we conducted to compare our method to five different methods on validation set:

- 3D Unet-pre: The 3D Unet which is based on input-level fusion (as shown in Figure 4(a)) [7].
- 3D Unet-post: The 3D Unet using decision-level fusion (as shown in Figure 4(b)) [19].
- MMTSN-WO-SCFB : Our MMTSN network but using concatenation rather than SCFB module for feature map fusion.
- MMTSN-WO-Loss_{SC} : Our MMTSN network but without SC loss function.
- MMTSN: Our proposed multi-modal tumor segmentation network.

Table 1. Dice score and HD95 of the proposed method on the test set.

	Dice $(\%)$			HD95 (mm)			
	ET	TC	WT	ET	TC	WT	
Mean	77.31	82.43	87.64	27.17	20.23	6.45	
Median	85.00	92.39	91.55	1.41	2.45	3.16	
25 quantile	75.95	86.08	86.49	1.00	1.41	2.00	
75 quantile	90.31	95.46	94.29	2.83	4.90	6.16	

 Table 2. Dice score and HD95 of the proposed method and other baseline methods on the validation set.

Method	Dice $(\%)$			HD95 (mm)		
Method	ET	TC	WT	\mathbf{ET}	TC	WT
3D Unet-pre	69.79	79.05	87.67	45.64	13.48	7.04
3D Unet-post	71.98	79.27	88.22	36.31	16.30	6.28
MMTSN-WO-SCFB	73.86	79.81	88.80	30.67	12.60	6.14
MMTSN-WO- $\mathcal{L}oss_{SC}$	75.94	79.67	87.12	21.89	14.00	7.45
MMTSN	76.37	80.12	88.23	21.39	6.68	6.49

In Table 2, compared to 3D Unet-pre and 3D Unet-post, our proposed methods (MMTSN-WO-SCFB, MMTSN-WO- $\mathcal{L}oss_{SC}$ and MMTSN) performed better both in Dice and HD95. Especially in the more challenging areas (TC and ET), the MMTSN achieved the best accuracy among all compared methods. This demonstrates the effectiveness of our designed architecture (see Figure 1).

Also in Table 2, one can be seen that the MMSTN with SCFB can achieve better results than MMTSN-WO-SCFB on both Dice score and HD95. It shows the advantage of SCFB for multi-modal feature fusion. Meanwhile, compared to MMTSN-WO- $\mathcal{L}oss_{SC}$, although MMTSN had no obvious improvement in Dice score, it greatly performed better in HD95 criterion. This reveals that SC loss can effectively achieve spatial constraints for segmentation results.

Additionally, Figure 5 shows the visual results of three different cases. For the edema region segmentation (green), even though all of the methods obtained 8 Liu et al.

comparable results in the easy and median case, the MMTSN still showed potential advantages in the hard case. For enhancing tumor segmentation (yellow), one can see that the MMTSN and MMTSN-WO- $\mathcal{L}oss_{SC}$ performed better than other methods, which is consistent with the quantitative result in Table 2. For the challenging necrotic and non-enhancing segmentation (red), the figure suggests that the MMTSN can obtain relatively better visual results among all the cases.

4 Conclusion

In this work, we proposed a 3D MMTSN for brain tumor segmentation. We constructed three sub-branches and a main branch to capture modality-specific and multi-modal features. In order to fuse useful information of different MR images, we introduced a spatial-channel attention based fusion block. Furthermore, a spatial loss was designed to constrain the relationship between different sub-regions of glioma. We evaluated our method on the multi-modal BraTs2020 dataset to demonstrate the effectiveness of the MMTSN framework. Future work aims to apply our method to other medical image segmentation scenarios.

References

- Bakas, S., Reyes, M., Jakab, A., Bauer, S., Rempfler, M., Crimi, A., et al.: Identifying the best machine learning algorithms for brain tumor segmentation, progression assessment, and overall survival prediction in the brats challenge. corr abs/1811.02629 (2018)
- Bakas, S., Akbari, H., Sotiras, A., Bilello, M., Rozycki, M., Kirby, J., Freymann, J., Farahani, K., Davatzikos, C.: Segmentation labels and radiomic features for the pre-operative scans of the TCGA-GBM collection. the Cancer Imaging Archive. Nat Sci Data 4, 170117 (2017)
- Bakas, S., Akbari, H., Sotiras, A., Bilello, M., Rozycki, M., Kirby, J., Freymann, J., Farahani, K., Davatzikos, C.: Segmentation labels and radiomic features for the pre-operative scans of the TCGA-LGG collection. The Cancer Imaging Archive 286 (2017)
- Bakas, S., Akbari, H., Sotiras, A., Bilello, M., Rozycki, M., Kirby, J.S., Freymann, J.B., Farahani, K., Davatzikos, C.: Advancing the cancer genome atlas glioma MRI collections with expert segmentation labels and radiomic features. Scientific data 4, 170117 (2017)
- Chen, H., Qi, Y., Yin, Y., Li, T., Liu, X., Li, X., Gong, G., Wang, L.: MMFNet: A multi-modality MRI fusion network for segmentation of nasopharyngeal carcinoma. Neurocomputing (2020)
- Chen, X., Liew, J.H., Xiong, W., Chui, C.K., Ong, S.H.: Focus, segment and erase: An efficient network for multi-label brain tumor segmentation (2018)
- Çiçek, Ö., Abdulkadir, A., Lienkamp, S.S., Brox, T., Ronneberger, O.: 3D U-Net: learning dense volumetric segmentation from sparse annotation. In: International conference on medical image computing and computer-assisted intervention. pp. 424–432. Springer (2016)

- Havaei, M., Davy, A., Warde-Farley, D., Biard, A., Courville, A., Bengio, Y., Pal, C., Jodoin, P.M., Larochelle, H.: Brain Tumor Segmentation with Deep Neural Networks. Medical Image Analysis 35, 18–31 (2017)
- Kamnitsas, K., Ledig, C., Newcombe, V.F., Simpson, J.P., Kane, A.D., Menon, D.K., Rueckert, D., Glocker, B.: Efficient multi-scale 3d cnn with fully connected crf for accurate brain lesion segmentation. Medical image analysis 36, 61–78 (2017)
- Li, N., Xiong, Z.: Automated brain tumor segmentation from multi-modality MRI data based on tamura texture feature and SVM model. Journal of Physics Conference Series 1168 (2019)
- Li, X., Dou, Q., Chen, H., Fu, C.W., Qi, X., Belavỳ, D.L., Armbrecht, G., Felsenberg, D., Zheng, G., Heng, P.A.: 3d multi-scale FCN with random modality voxel dropout learning for intervertebral disc localization and segmentation from multi-modality MR images. Medical image analysis 45, 41–54 (2018)
- Meier, R., Bauer, S., Slotboom, J., Wiest, R., Reyes, M.: Appearance-and contextsensitive features for brain tumor segmentation. In: MICCAI BraTS Workshop (2014)
- Menze, B.H., Jakab, A., Bauer, S., Kalpathy-Cramer, J., Farahani, K., Kirby, J., Burren, Y., Porz, N., Slotboom, J., Wiest, R., et al.: The Multimodal Brain Tumor Image Segmentation Benchmark (BRATS). IEEE Transactions on Medical Imaging 34(10), 1993–2024 (2015)
- Ronneberger, O., Fischer, P., Brox, T.: U-net: Convolutional networks for biomedical image segmentation. In: International Conference on Medical image computing and computer-assisted intervention. pp. 234–241. Springer (2015)
- Wang, G., Li, W., Ourselin, S., Vercauteren, T.: Automatic brain tumor segmentation using cascaded anisotropic convolutional neural networks. In: International MICCAI brainlesion workshop. pp. 178–190. Springer (2017)
- Wen, P.Y., Kesari, S.: Malignant gliomas in adults. New England Journal of Medicine 359(5), 492–507 (2008)
- Zhang, W., Li, R., Deng, H., Wang, L., Lin, W., Ji, S., Shen, D.: Deep convolutional neural networks for multi-modality isointense infant brain image segmentation. NeuroImage 108, 214–224 (2015)
- Zhou, C., Ding, C., Lu, Z., Wang, X., Tao, D.: One-pass multi-task convolutional neural networks for efficient brain tumor segmentation. In: International Conference on Medical Image Computing and Computer-Assisted Intervention. pp. 637– 645. Springer (2018)
- Zhou, T., Ruan, S., Canu, S.: A review: Deep learning for medical image segmentation using multi-modality fusion. Array 3, 100004 (2019)
- Zhuang, X.: Multivariate mixture model for myocardial segmentation combining multi-source images. IEEE transactions on pattern analysis and machine intelligence 41(12), 2933–2946 (2019)

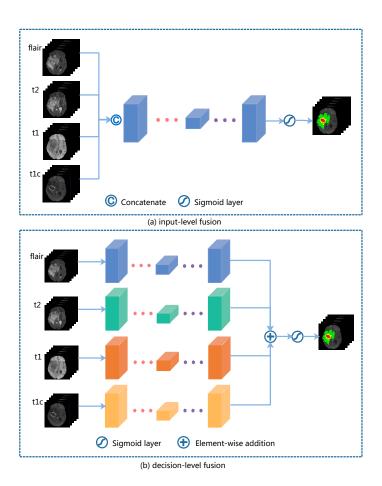

Fig. 4. The architecture of two fusion strategies. Input-level fusion directly concatenates multi-modal images as input, while decision-level fusion adds the output of each modality-specific sub-branch to get the final segmentation result. Note that skip connections are not marked, but they are actually involved in both fusion strategies.

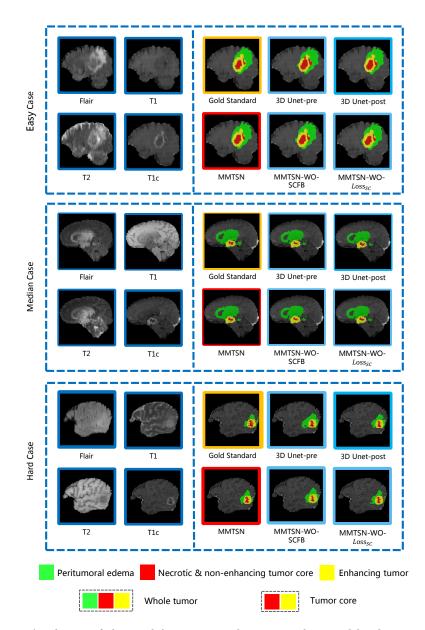

Fig. 5. Axial view of three validation cases: the easy, medium and hard case among the validation set, respectively. Our method MMTSN incorporated with SCFB and SC can achieve the best visual result.